

---

Keogh MJ, Pyle A, Daud D, Griffin H, Douroudis K, Eglon G, Miller J, Horvath R, Chinnery PF. [Clinical heterogeneity of primary familial brain calcification due to a novel mutation in PDGFB](#). *Neurology* 2015, 84(17), 1818-1820.

**Copyright:**

© 2015 American Academy of Neurology

This is an open access article distributed under the Creative Commons Attribution License, which permits unrestricted use, distribution, and reproduction in any medium, provided the original work is properly cited.

**DOI link to article:**

<http://dx.doi.org/10.1212/WNL.0000000000001517>

**Date deposited:**

30/06/2015



This work is licensed under a [Creative Commons Attribution 4.0 International License](#)

publication of the *Oxford Specialist Handbook Parkinson's Disease and Other Movement Disorders* (Oxford University Press, 2008) and of Marsden's *Book of Movement Disorders* (Oxford University Press, 2012). He received funding for travel from GlaxoSmithKline, Orion Corporation, Ipsen, and Merz Pharmaceuticals. Go to [Neurology.org](http://Neurology.org) for full disclosures.

Received July 29, 2014. Accepted in final form December 10, 2014.

Correspondence to Prof. Bhatia: [k.bhatia@ion.ucl.ac.uk](mailto:k.bhatia@ion.ucl.ac.uk)

© 2015 American Academy of Neurology

1. Schneider SA, Hardy J, Bhatia KP. Syndromes of neurodegeneration with brain iron accumulation (NBIA): an update on clinical presentations, histological and genetic underpinnings, and treatment considerations. *Mov Disord* 2012;27:42–53.
2. Kruer MC, Boddaert N, Schneider SA, et al. Neuroimaging features of neurodegeneration with brain iron accumulation. *AJNR Am J Neuroradiol* 2012;33:407–414.
3. Schipper HM. Neurodegeneration with brain iron accumulation: clinical syndromes and neuroimaging. *Biochim Biophys Acta* 2012;1822:350–360.
4. McNeill A, Birchall D, Hayflick SJ, et al. T2\* and FSE MRI distinguishes four subtypes of neurodegeneration with brain iron accumulation. *Neurology* 2008;70:1614–1619.
5. Lehn A, Mellick G, Boyle R. Teaching NeuroImages: neuroferritinopathy. *Neurology* 2011;77:e107.
6. Vidal R, Ghetti B, Takao M, et al. Intracellular ferritin accumulation in neural and extraneural tissue characterizes a neurodegenerative disease associated with a mutation in the ferritin light polypeptide gene. *J Neuropathol Exp Neurol* 2004;63:363–380.
7. Li W, Wu B, Batrachenko A, et al. Differential developmental trajectories of magnetic susceptibility in human brain gray and white matter over the lifespan. *Hum Brain Mapp* 2014;35:2698–2713.

Michael J. Keogh, MRCP  
Angela Pyle, PhD  
Danial Daud, MBBS  
Helen Griffin, PhD  
Konstantinos Douroudis,  
PhD  
Gail Eglon, RN  
James Miller, PhD, MRCP  
Rita Horvath, MD, PhD  
Patrick F. Chinnery, PhD,  
FRCP, FMedSci

## CLINICAL HETEROGENEITY OF PRIMARY FAMILIAL BRAIN CALCIFICATION DUE TO A NOVEL MUTATION IN PDGFB

OPEN

Primary familial basal ganglia calcification (PFBC) (previously known as idiopathic basal ganglia calcification or Fahr disease) is an autosomal dominant neurodegenerative disorder characterized by bilateral cerebral calcification primarily affecting the basal ganglia. Recently, mutations in *SLC20A2*,<sup>1</sup> *PDGFRB*,<sup>2</sup> and *PDGFB*<sup>3,4</sup> have been identified as causing PFBC. However, other than the original study,<sup>3</sup> there has been a paucity of descriptions of families with PFBC.<sup>5</sup>

Herein, we describe 4 cases of PFBC within a family due to a novel mutation in exon 4 of the *PDGFB* gene (c.C3657T:p.P122L) highlighting significant phenotypic heterogeneity.

**Cases. Patient III.2.** A 31-year-old woman presented with acute psychosis. She was diagnosed in childhood with mild learning difficulties, but reached normal motor milestones. Over the next 6 years, she had recurrent episodes of psychosis and depression requiring admission. At age 36, a CT scan of her head revealed basal ganglia calcification precipitating neurologic referral (figure, A.b).

Examination revealed jerky ocular pursuit, generalized chorea, and midline ataxia. Investigations revealed a normal full blood count, biochemistry, and autoantibodies. An EEG showed no encephalopathic features.

There was no family history of any neurologic disorder; however, the examining neurologist noted that the patient's mother, accompanying her to clinic, was ataxic (patient II.4).

**Patient II.4.** A retired shop worker was referred aged 60 years (figure). Both parents died in their 70s with no neurologic symptoms before death. She had 3 siblings, none of whom she remained in contact with.

She had episodic psychosis and depression for more than 20 years, and a 2-year history of falls and unsteady gait. Medical history included hypertension and heavy smoking. Examination revealed a severe midline ataxia with jerky ocular pursuit. There were no cognitive abnormalities or extrapyramidal features.

Serum biochemistry (including calcium and phosphate) was normal. A muscle biopsy showed normal histology, normal mitochondrial biochemical studies, and no mitochondrial DNA deletions. An EEG revealed transient sharp waves in the temporal regions. MRI showed calcium deposition in the globus pallidus and dentate (figure, A.d).

Over the next 5 years, her ataxia progressed but cognition remained normal (Mini-Mental State Examination score 28/30 at age 66).

**Patient III.5.** A woman aged 40 years was referred with a 2-year history of gait disturbance. She had no psychiatric history, cognitive symptoms, or evidence of abnormal movements. Examination revealed normal cognition, but a midline ataxia. A CT brain scan showed bilateral calcification of the globus pallidus (figure, A.c). Three years later, she developed a complex motor tic, and dystonic posturing of both feet. Formal neuropsychometry remained normal.

**Patient IV.4.** A 20-year-old woman was referred with a gait disturbance. She had no other medical or psychiatric history. Neurologic examination was normal. Brain MRI revealed small frontal noncalcified white matter changes not in keeping with PFBC, and no evidence of calcium in the basal ganglia even with susceptibility-weighted imaging (figure, A.a).

Supplemental data  
at [Neurology.org](http://Neurology.org)

**Figure** Neuroimaging features and genotype details of affected individuals



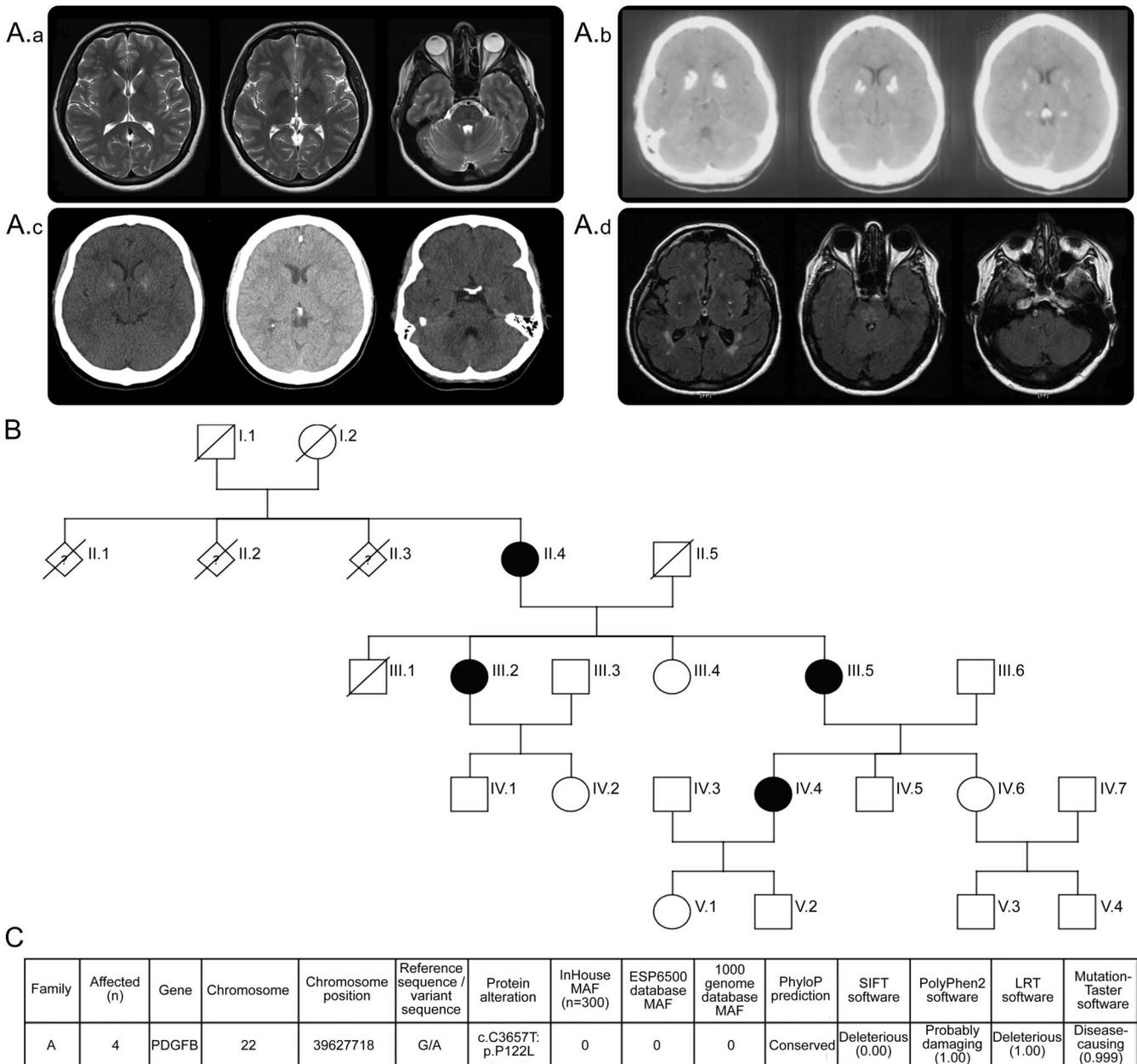

(A) CT and MRI scans of cases. (A.a) Case IV.4 (age 20 years): T2 MRI scan with no evidence of calcium deposition within the basal ganglia. (A.b) Case III.2 (age 36 years): CT scan showing calcium deposition in the caudate, lentiform nuclei, and thalamus. (A.c) Case III.5 (age 40 years): CT scan showing isolated subtle calcium deposition in the globus pallidus. (A.d) Case II.4 (age 66 years): T1 MRI showing calcification in the globus pallidus together with periventricular and pontine vascular white matter changes. (B) Pedigree of the family with the *PDGFB* p.P122L mutation. Black = affected individuals; clear = unaffected. (C) Details of the mutation found in affected individuals. MAF = minor allele frequency.

**Patients III.1 and III.4.** Aged 42 and 46 years, respectively, patients III.1 and III.4 were clinically unaffected. Patient III.1 died of a traumatic injury with no evidence of basal ganglia calcification at autopsy. Patient III.4 refused imaging studies.

**Exome sequencing.** Whole-exome sequencing was performed on patients III.2, II.4, III.5, and IV.4 (appendix e-1 on the *Neurology*<sup>®</sup> Web site at Neurology.org) revealing a shared novel missense mutation in exon 4 of *PDGFB* (c.C3657T:p.P122L), not seen in the 1000

Genomes or ESP6500 database (figure, C), and predicted to be pathogenic by 4 software programs and conserved across all species (MutationTaster). This mutation was confirmed present in cases and absent in unaffected relatives with Sanger sequencing (III.1 and III.4). The p.P122L mutation is in the same exon as published pathogenic alleles.<sup>3,6</sup>

**Discussion.** These cases highlight the phenotypic heterogeneity of mutations in *PDGFB*. Two patients exhibited an early psychiatric phenotype followed by

late-onset ataxia or chorea; an isolated movement disorder was identified in a third. All 3 had ataxia, which has been described in isolated cases,<sup>5</sup> but not consistently in *PDGFB* families.<sup>3</sup> In addition, the ataxia in our cases occurred without obvious cerebellar calcification. This suggests that (1) the mechanism may not be primarily mediated by calcium deposition (although we cannot exclude the presence of microcalcification), and (2) there is significant clinical overlap with common neurologic and psychiatric disorders.<sup>5</sup> Our data also show a heterogeneous radiologic phenotype that may be much milder than previously described,<sup>3</sup> and similar to *PDGFRB* families.<sup>7</sup> In keeping with this, case IV.4 showed no basal ganglia calcification and a normal neurologic examination at age 20 years, providing the first evidence of potential incomplete radiologic penetrance for a pathogenic *PDGFB* mutation, highlighting that normal imaging does not exclude the diagnosis of PFBC.

*From the Wellcome Centre for Mitochondrial Research (M.J.K., A.P., D.D., H.G., K.D., G.E., R.H., P.F.C.), Institute of Genetic Medicine, Centre for Life, Newcastle University; and Royal Victoria Infirmary (M.J.K., J.M., R.H., P.F.C.), Newcastle Upon Tyne, UK.*

*Author contributions: M.J. Keogh: study concept and design, analysis and interpretation of data, acquisition of data, statistical analysis, drafting/revising the manuscript. A. Pyle: analysis and interpretation of data, statistical analysis. D. Daud: analysis or interpretation of data, acquisition of data, drafting manuscript for content. H. Griffin: statistical analysis. K. Douroudis: statistical analysis. G. Eglon: acquisition of data. J. Miller: acquisition of data, drafting the manuscript. R. Horvath: study concept and design. P.F. Chinnery: study concept and design, analysis and interpretation of data, study supervision, drafting the manuscript.*

*Study funding: Dr. Michael Keogh is a Wellcome Trust Clinical Research Training Fellow. Prof. Horvath is supported by the Medical Research Council (UK) (G1000848) and the European Research Council (309548). Prof. Chinnery is a Wellcome Trust Senior Fellow in Clinical Science and National Institute for Health Research*

*Senior Investigator. He receives funding from the Medical Research Council and the National Institute for Health Research Biomedical Research Centre for Ageing and Age-Related Disease award to the Newcastle Upon Tyne Foundation Hospitals National Health Service Trust.*

*Disclosure: The authors report no disclosures relevant to the manuscript. Go to [Neurology.org](http://Neurology.org) for full disclosures. The Article Processing Charge was paid by Wellcome Trust.*

*This is an open access article distributed under the Creative Commons Attribution License, which permits unrestricted use, distribution, and reproduction in any medium, provided the original work is properly cited.*

*Received August 19, 2014. Accepted in final form December 15, 2014.*

*Correspondence to Prof. Chinnery: [p.f.chinnery@newcastle.ac.uk](mailto:p.f.chinnery@newcastle.ac.uk)*

© 2015 American Academy of Neurology

1. Wang C, Li Y, Shi L, et al. Mutations in SLC20A2 link familial idiopathic basal ganglia calcification with phosphate homeostasis. *Nat Genet* 2012;44:254–256.
2. Nicolas G, Pottier C, Maltete D, et al. Mutation of the PDGFRB gene as a cause of idiopathic basal ganglia calcification. *Neurology* 2013;80:181–187.
3. Keller A, Westenberger A, Sobrido MJ, et al. Mutations in the gene encoding PDGF-B cause brain calcifications in humans and mice. *Nat Genet* 2013;45:1077–1082.
4. Nicolas G, Rovelet-Lecrux A, Pottier C, et al. PDGFB partial deletion: a new, rare mechanism causing brain calcification with leukoencephalopathy. *J Mol Neurosci* 2014;53:171–175.
5. Hayashi T, Legati A, Nishikawa T, Coppola G. First Japanese family with primary familial brain calcification due to a mutation in the PDGFB gene: an exome analysis study. *Psychiatry Clin Neurosci* 2015;69:77–83.
6. Nicolas G, Jacquin A, Thauvin-Robinet C, et al. A de novo nonsense PDGFB mutation causing idiopathic basal ganglia calcification with laryngeal dystonia. *Eur J Hum Genet* 2014;22:1236–1238.
7. Nicolas G, Pottier C, Charbonnier C, et al. Phenotypic spectrum of probable and genetically-confirmed idiopathic basal ganglia calcification. *Brain* 2013;136:3395–3407.

## Share Your Artistic Expressions in *Neurology* ‘Visions’

AAN members are urged to submit medically or scientifically related artistic images, such as photographs, photomicrographs, and paintings, to the “Visions” section of *Neurology*<sup>®</sup>. These images are creative in nature, rather than the medically instructive images published in the *NeuroImages* section. The image or series of up to six images may be black and white or color and must fit into one published journal page. Accompanying description should be 100 words or less; the title should be a maximum of 96 characters including spaces and punctuation.

Learn more at [www.aan.com/view/Visions](http://www.aan.com/view/Visions), or upload a Visions submission at [submit.neurology.org](http://submit.neurology.org).

# Neurology<sup>®</sup>

## Clinical heterogeneity of primary familial brain calcification due to a novel mutation in *PDGFB*

Michael J. Keogh, Angela Pyle, Daniyal Daud, et al.  
*Neurology* 2015;84;1818-1820 Published Online before print April 1, 2015  
DOI 10.1212/WNL.0000000000001517

This information is current as of April 1, 2015

<b>Updated Information &amp; Services</b>	including high resolution figures, can be found at: <a href="http://www.neurology.org/content/84/17/1818.full.html">http://www.neurology.org/content/84/17/1818.full.html</a>
<b>Supplementary Material</b>	Supplementary material can be found at: <a href="http://www.neurology.org/content/suppl/2015/04/01/WNL.0000000000001517.DC1.html">http://www.neurology.org/content/suppl/2015/04/01/WNL.0000000000001517.DC1.html</a>
<b>References</b>	This article cites 7 articles, 2 of which you can access for free at: <a href="http://www.neurology.org/content/84/17/1818.full.html##ref-list-1">http://www.neurology.org/content/84/17/1818.full.html##ref-list-1</a>
<b>Subspecialty Collections</b>	This article, along with others on similar topics, appears in the following collection(s): <b>All Movement Disorders</b> <a href="http://www.neurology.org/cgi/collection/all_movement_disorders">http://www.neurology.org/cgi/collection/all_movement_disorders</a> <b>Basal ganglia</b> <a href="http://www.neurology.org/cgi/collection/basal_ganglia">http://www.neurology.org/cgi/collection/basal_ganglia</a> <b>Cerebellum</b> <a href="http://www.neurology.org/cgi/collection/cerebellum">http://www.neurology.org/cgi/collection/cerebellum</a> <b>Dystonia</b> <a href="http://www.neurology.org/cgi/collection/dystonia">http://www.neurology.org/cgi/collection/dystonia</a> <b>Gait disorders/ataxia</b> <a href="http://www.neurology.org/cgi/collection/gait_disorders_ataxia">http://www.neurology.org/cgi/collection/gait_disorders_ataxia</a>
<b>Permissions &amp; Licensing</b>	Information about reproducing this article in parts (figures, tables) or in its entirety can be found online at: <a href="http://www.neurology.org/misc/about.xhtml#permissions">http://www.neurology.org/misc/about.xhtml#permissions</a>
<b>Reprints</b>	Information about ordering reprints can be found online: <a href="http://www.neurology.org/misc/addir.xhtml#reprintsus">http://www.neurology.org/misc/addir.xhtml#reprintsus</a>

*Neurology*® is the official journal of the American Academy of Neurology. Published continuously since 1951, it is now a weekly with 48 issues per year. Copyright © 2015 American Academy of Neurology. All rights reserved. Print ISSN: 0028-3878. Online ISSN: 1526-632X.

